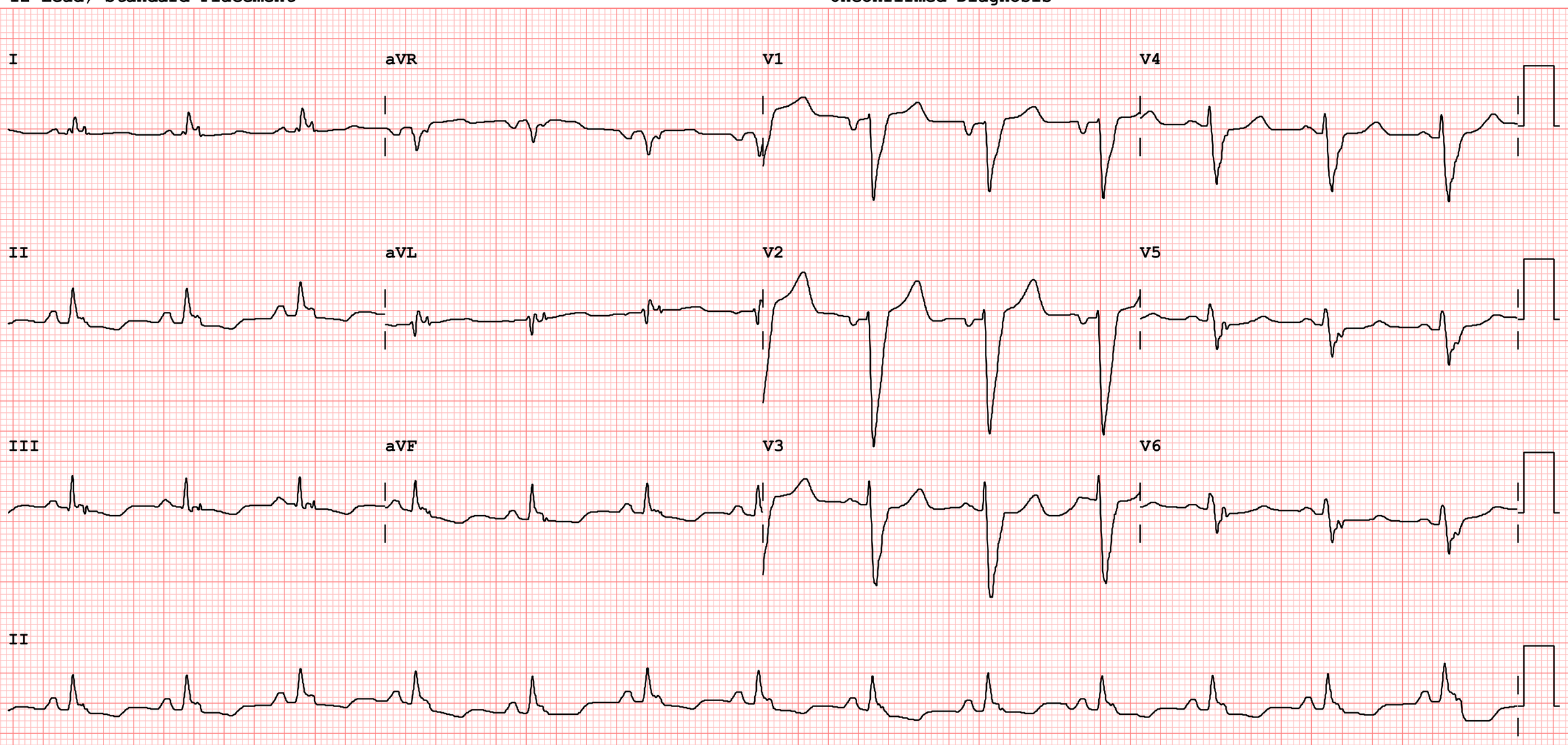
MIRZA ZIAULLA BAIG 07/03/2024 19:21:13

66 Years Male SRINIVASA HEART CENTRE,HNK,WGL.

Rate	79	. SINUS RHYTHM.....normal P axis, V-rate 50- 99
RR	759	. LEFT ATRIAL ENLARGEMENT.....P, P'>60mS, <-0.15mV V1
PR	151	. NONSPECIFIC INTRAVENTRICULAR CONDUCTION DELAY.....QRSd >115mS, not LBBB/RBBB
QRSD	157	. MINIMAL ST DEPRESSION, DIFFUSE LEADS.....ST <-0.03mV, ant/lat/inf
QT	449	. BASELINE WANDER IN LEAD(S) V3,V6
QTcB	515	
QTcF	492	
--AXIS--		
P	67	
QRS	49	
T	-70	

- ABNORMAL ECG -

12 Lead; Standard Placement Unconfirmed Diagnosis



Device: Speed: 25 mm/sec Limb: 10 mm/mV Chest: 10.0 mm/mV F 60~ 0.15-150 Hz 100B CL P?